

Diagram of organs of speech

Diagram of Organs of Speech: An In-Depth Exploration The diagram of organs of speech provides a comprehensive visualization of the vital components involved in human speech production. Understanding these organs is fundamental for linguists, speech therapists, language learners, and anyone interested in the mechanics of spoken language. By examining a detailed diagram and exploring the functions of each organ, one gains insight into how sounds are generated, shaped, and articulated, contributing to effective communication across diverse languages and dialects.

Introduction to the Organs of Speech Human speech is a complex coordinated effort involving multiple organs working in harmony. These organs can be classified broadly into two categories: the vocal organs (also known as phonatory organs) and the resonatory organs. The vocal organs generate sound, while the resonatory organs modify and refine this sound to produce recognizable speech sounds.

A typical diagram of organs of speech illustrates these components, highlighting their precise locations and functions. This visual aid is essential for students and professionals to understand the intricacies of speech production and diagnose speech disorders effectively.

Major Components of the Diagram of Organs of Speech

- 1. The Vocal Folds (Vocal Cords)**
Location: Situated within the larynx (voice box)
Function: Responsible for phonation by vibrating as air passes through them, creating voiced sounds such as /b/, /d/, /g/, etc.
Significance: The tension and length of the vocal cords influence pitch and tone.

- 2. The Larynx (Voice Box)**
Location: Situated at the top of the trachea
Function: Houses the vocal folds; plays a role in voice modulation and protecting the airway during swallowing.
Additional Info: Sometimes called the "voice box," it is vital for voice production.

- 3. The Pharynx**
Location: Throat region extending from the base of the skull to the larynx
Function: Acts as a resonating chamber; shapes sounds and aids in swallowing.
Importance: Contributes to the quality and timbre of speech sounds.

- 4. The Oral Cavity (Mouth)**
Components: Tongue, teeth, lips, hard palate, soft palate (velum)
Function: Critical in articulating most speech sounds; modifies airflow and sound waves.
Role in Articulation: Different sounds are produced by adjusting these structures.

- 5. The Tongue**
Location: Inside the oral cavity, capable of complex movements
Function: Primary articulator for many consonants and vowels; shapes sounds by touching or proximity to other parts.
Examples: Produces /t/, /d/, /l/, /r/, and vowel sounds like /a/, /i/, /u/.

- 6. The Lips**
Function: Essential for producing bilabial sounds (/p/, /b/, /m/) and rounding vowels (/u/, /o/)
Movement: Can open, close, and purse to modify sounds.

- 7. The Teeth**
Function: Aid in producing dental sounds (/ʔ/, /ð/) and assist with articulation.
Interaction: Work closely with the tongue during speech.

- 8. The Hard Palate and Soft Palate (Velum)**
Hard Palate: Bony front part; provides a surface for the tongue to contact.
Soft Palate (Velum): Flexible muscular part at the back of the roof of the mouth; raises to close off the nasal cavity during oral speech and lowers for nasal sounds (/m/, /n/).

- 9. The Nasal Cavity**
Function: Resonates sounds, especially nasal consonants.
Mechanism: Soft palate lowers to allow airflow through the nose during nasal sounds.

- 10. The Alveolar Ridge**
Location: Ridge just behind the upper front teeth
Function: Articulates alveolar sounds like /t/, /d/, /s/, /z/.

- 11. The Glottis**
Location: Opening between the vocal cords within the larynx
Function: Controls airflow

and pitch; involved in glottal stops (/ʔ/).¹² The Uvula
 Location: Small fleshy extension at the back of the soft palate
 Function: Contributes to sounds like /r/ in some languages and aids in swallowing.
 Significance of the Diagram of Organs of Speech
 The diagram is not merely a static image; it embodies the dynamic nature of speech production. By understanding the precise placement and function of each organ, professionals can better diagnose speech impediments, develop effective speech therapy techniques, and assist language learners in mastering pronunciation. Furthermore, the diagram aids in understanding phonetics—the study of speech sounds—and phonology, the organization of sounds within a language. It also plays a vital role in technological applications such as speech synthesis, recognition systems, and language learning software.

Applications of the Diagram of Organs of Speech

1. Speech Therapy and Rehabilitation
 Identifying physical causes of speech disorders
 Designing targeted exercises to strengthen specific organs
2. Language Learning and Pronunciation
 Visual aids to help learners articulate sounds accurately
 Understanding the physical mechanics behind pronunciation
3. Linguistic Research
 Analyzing phonetic variations across languages
 Studying sound changes and dialectal differences
4. Speech Technology Development
 Improving speech recognition algorithms
 Creating realistic text-to-speech synthesis systems

Conclusion
 The diagram of organs of speech serves as a foundational tool in understanding how humans produce spoken language. By exploring the detailed anatomy and functions of each organ—from the vocal folds and larynx to the tongue, lips, and palate—one appreciates the remarkable complexity of speech mechanisms. This knowledge is instrumental in various fields, including linguistics, speech therapy, education, and technology. Visualizing these organs and their roles enhances our ability to analyze, teach, and improve speech production, ultimately fostering clearer communication and better understanding across languages and cultures.

Diagram of Organs of Speech: An In-Depth Exploration
 Understanding the human speech mechanism requires a comprehensive examination of the intricate network of organs involved in producing spoken language. The diagram of organs of speech serves as a vital visual tool, offering insights into the complex coordination required for articulation, phonation, and resonance. This article provides an extensive review of these organs, their functions, interrelations, and significance in speech science, linguistics, and clinical applications.

Introduction to the Organs of Speech
 Speech production is a highly coordinated physiological process involving multiple organs working harmoniously. These organs can be broadly categorized into respiratory, phonatory, resonatory, and articulatory systems. The diagram of organs of speech typically illustrates these components, offering a visual map for researchers, clinicians, language educators, and students.

Understanding each organ's role is essential for diagnosing speech disorders, developing speech synthesis technologies, and advancing linguistic theories. This review aims to dissect each component thoroughly, emphasizing their anatomical features, functional roles, and interdependencies.

Major Components of the Speech Organs
 The organs of speech are often depicted in a layered manner, starting from the respiratory system and extending to the articulatory structures. The primary

components include: Respiratory System Laryngeal System (Voice Production) Resonatory System Articulatory System Each system encompasses specific organs that contribute uniquely to speech production.

Respiratory System: The Powerhouse The foundation of speech begins with controlled airflow, generated by the respiratory system.

Key Organs: Lungs: The primary source of airflow, functioning as a pump. Trachea: The conduit channel directing airflow from lungs to larynx. Diaphragm: A dome-shaped muscle essential for lung expansion and contraction. Intercostal Muscles: Assist in expanding and contracting the thoracic cavity.

Functional Role: The respiratory system supplies a steady and controlled airflow that fuels phonation. Variations in airflow volume and pressure influence pitch, loudness, and speech intensity.

Laryngeal System: The Voice Generator The larynx, often called the voice box, plays a crucial role in phonation.

Key Organs: Larynx: Composed of cartilages (thyroid, cricoid, arytenoids), muscles, and vocal folds. Vocal Folds (Vocal Cords): Vibrate to produce voiced sounds. Glottis: The space between the vocal folds, modulating airflow.

Functional Role: The vocal folds vibrate as air passes through, producing sound waves. Pitch is regulated by tension and length adjustments of the vocal cords, controlled by intrinsic laryngeal muscles. The larynx also acts as a protective mechanism during swallowing.

Resonatory System: Shaping the Voice Resonance modifies the raw sound generated by the larynx, giving each voice its unique quality.

Key Organs: Pharynx: A muscular tube extending from the nasal cavity to the larynx. Nasal Cavity: Contributes to nasal sounds (e.g., /m/, /n/). Oral Cavity: The primary resonator for most speech sounds. Sinuses: Air-filled cavities that influence resonance and timbre.

Functional Role: Resonators amplify and filter the sound, affecting quality, tone, and clarity. Adjustments in the shape and size of these cavities modify spectral qualities of speech.

Articulatory System: The Shaping Instruments The most dynamic component, responsible for producing specific speech sounds.

Key Organs: Tongue: The most versatile articulator, capable of precise movements. Lips: Responsible for bilabial sounds and shaping airflow. Teeth: Aid in producing dental and labiodental sounds. Alveolar Ridge: The bony ridge behind the upper teeth. Hard Palate: The bony roof of the mouth, used for palatal sounds. Soft Palate (Velum): Controls nasal airflow and resonance. Mandible (Lower Jaw): Facilitates movement of lips and tongue. Velar and Uvula: Involved in velar sounds and nasalization.

Functional Role: Articulators modify the shape of the oral cavity and control airflow direction, enabling the production of consonants, vowels, and various speech sounds.

Interplay and Coordination of Speech Organs Effective speech production necessitates precise timing and coordination among all speech organs. For example: During vowel production, the lungs provide airflow, the vocal folds vibrate, and the oral cavity shapes the sound into specific vowel qualities. Consonant articulation often involves rapid movements of the tongue, lips, and palate, with simultaneous adjustments in the vocal folds and resonance chambers.

Disruptions or anomalies in any component can lead to speech disorders such as dysarthria, apraxia, or voice disorders.

Diagram of Organs of Speech: Visual Representation and Its Significance The diagram of organs of speech typically presents a sagittal or lateral view of the head and neck, highlighting the spatial arrangement of the organs. Such diagrams serve multiple purposes:

Educational Tool: Clarifies the anatomy for students and learners.

Clinical Reference: Aids in diagnosing speech and voice disorders.

Research Applications: Facilitates studies in phonetics, speech synthesis, and therapy. High-quality diagrams often include labeled

parts, cross-sectional views, and color-coded regions to distinguish different systems. Applications in Speech Science and Clinical Practice Understanding the detailed anatomy of speech organs has practical implications: Speech Therapy and Rehabilitation Identifying anatomical causes of speech disorders. Designing targeted therapy exercises. Monitoring progress through imaging and visual aids. Linguistic and Phonetic Research Analyzing articulatory features of languages. Developing articulatory synthesis models. Studying speech variations and accents. Technological Innovations Speech recognition systems benefit from detailed knowledge of articulation. Speech synthesis relies on accurate models of vocal tract resonances. Surgical interventions for speech impairments require precise anatomical understanding. Emerging Technologies and Future Directions Advancements such as MRI, ultrasound imaging, and 3D modeling have revolutionized the visualization of speech organs, providing dynamic insights into articulation processes. Future research aims to: Develop real-time visualization tools for speech therapy. Create personalized models for speech synthesis. Enhance understanding of how neurological factors influence anatomical movements. Conclusion The diagram of organs of speech encapsulates the remarkable complexity of human speech production. From the lungs to the lips, each component plays an indispensable role, seamlessly integrating into a rapid, coordinated process that enables our rich diversity of spoken language. As technology and scientific understanding advance, detailed anatomical diagrams will remain central to education, clinical practice, and innovation in speech sciences. Understanding these organs not only enriches our appreciation of human communication but also paves the way for improved therapies, technological developments, and a deeper grasp of the biological foundations of language.

Question Answer

What is a diagram of organs of speech used for?

A diagram of organs of speech is used to illustrate the various parts involved in speech production, such as the mouth, tongue, vocal cords, and nasal cavity, helping learners understand how speech sounds are produced.

Which organs of speech are typically highlighted in such diagrams?

Commonly highlighted organs include the tongue, lips, teeth, palate, uvula, vocal cords, pharynx, and nasal cavity.

How does the diagram of organs of speech assist in speech therapy?

It helps speech therapists and patients visualize the anatomy involved in speech production, facilitating targeted exercises and understanding of speech disorders.

Can a diagram of organs of speech help in learning different languages?

Yes, it aids learners in understanding how various sounds are produced, which is especially helpful when mastering pronunciation in new languages.

What are the main differences between the diagrams of speech organs for consonants and vowels?

While the basic organs are similar, diagrams for consonants often emphasize tongue placement and airflow restriction, whereas vowel diagrams focus on tongue position and mouth openness.

Are there digital or interactive diagrams of speech organs available?

Yes, many educational platforms offer interactive diagrams and animations that demonstrate how speech organs move during speech production.

How detailed are typical diagrams of organs of speech used in educational settings?

They range from simple labeled illustrations for beginners to detailed anatomical diagrams for advanced students and professionals.

Why is it important to understand the diagram of organs of speech in linguistics?

Understanding the anatomy helps linguists analyze sound patterns, phonetics, and the physical aspects of language production.

Can the diagram of organs of speech be used to explain speech disorders?

Yes, it helps identify which organs may be involved or affected in speech disorders like lisping, stuttering, or apraxia.

Where can I find reliable diagrams of organs of speech for study purposes?

Reliable sources include educational websites, anatomy textbooks, speech therapy resources, and online platforms specializing in linguistics and phonetics.

Related keywords: speech organs, vocal apparatus, phonetics diagram, articulatory system, speech production, vocal tract, articulators, phonetic organs, speech mechanism, articulation diagram

Draw and label human speech organ

Draw and label human speech organ Understanding the human speech organs is essential for appreciating how humans produce speech sounds. These organs work together harmoniously to enable us to speak, sing, and communicate effectively. In this article, we will explore the different parts involved in speech production, provide detailed diagrams for drawing and labeling, and explain their functions comprehensively. Whether you're a student, teacher, or language enthusiast, this guide will help you understand the complex machinery behind human speech.

Introduction to Human Speech Organs

The human speech system consists of various organs located in the respiratory, phonatory, and articulatory systems. These organs work in unison to produce sound waves that our brain interprets as speech. The primary speech organs include the lungs, larynx (voice box), vocal cords, oral cavity, tongue, lips, palate, and nasal cavity. Understanding each component's structure and function is crucial for mastering the anatomy of speech production. To facilitate learning, we will discuss how to draw and label these organs accurately.

How to Draw and Label the Human Speech Organ System

Before drawing, gather the following materials:

- Pencil and eraser
- Colored pencils or markers (for clarity)
- A blank sheet of paper

Follow these step-by-step instructions to create a detailed diagram:

Step 1: Draw the Respiratory System

Start by sketching the lungs: draw two elongated oval shapes side by side in the lower part of your paper. Connect the lungs to the trachea (windpipe): draw a vertical tube beneath the lungs that extends upward. From the top of the trachea, draw the larynx (voice box): a box-shaped structure situated at the top of the trachea, just below the throat.

Step 2: Illustrate the Phonatory System

Inside the larynx, draw the vocal cords (vocal folds): two horizontal lines or bands across the larynx. Show open and closed positions of the vocal cords to depict how sound is produced.

Step 3: Draw the Articulatory System

Above the larynx, sketch the oral cavity: outline the mouth opening, including the lips. Inside the oral cavity, draw the tongue: a curved, elongated shape occupying the lower part of the mouth. Add the hard palate: the roof of the mouth, a horizontal line separating the oral cavity from the nasal cavity. Sketch the soft palate (velum): a curved structure extending from the hard palate towards the back of the mouth. Draw the teeth along the upper and lower jaw. Include the nasal cavity: a space above the palate, connected to the pharynx.

Step 4: Label All Components Clearly

Using lines or arrows, label each part accurately. Consider using different colors for different systems to enhance clarity:

- Blue for respiratory organs (lungs, trachea)
- Red for phonatory organs (larynx, vocal cords)
- Green for articulatory organs (tongue, palate, lips, teeth)
- Purple for nasal components

Sample labels include: Lungs, Trachea (Windpipe), Larynx (Voice Box), Vocal Cords (Vocal Folds), Oral Cavity, Tongue, Hard Palate, Soft Palate (Velum), Teeth, Lips, Nasal Cavity.

Detailed Explanation of Human Speech Organs and Their Functions

Understanding the function of each organ enriches the knowledge of speech production. Here's a detailed overview:

- Lungs:** The lungs are responsible for providing the airflow necessary for speech. They act as the power source by supplying a steady stream of air during speech production.
- Trachea (Windpipe):** The trachea conducts air from the lungs to the larynx and vice versa. It forms the main airway and is essential for breathing and voice production.
- Larynx (Voice Box):** Located at the top of the trachea, the larynx houses the vocal cords. It acts as a sound generator and also protects the airway during swallowing.
- Vocal Cords (Vocal Folds):** These are two

bands of muscle tissue that vibrate as air passes through them, producing sound. Tension and length of the cords change the pitch and tone of the voice.

Oral CavityThe mouth cavity is crucial for articulating speech sounds. It acts as a resonating chamber and contains several articulatory organs.

TongueThe tongue is highly flexible and plays a vital role in shaping sounds. It moves to different positions to produce various speech sounds.

Hard and Soft PalateThe hard palate forms the roof of the mouth and serves as a surface against which the tongue presses to produce certain sounds. The soft palate (velum) elevates to close off the nasal cavity during speech, preventing nasal sounds unless nasal sounds are intended.

Teeth and LipsTeeth help in producing consonant sounds like /t/ and /d/. Lips shape sounds like /p/, /b/, and /m/.

Nasal CavityThe nasal cavity allows for nasal sounds such as /m/, /n/, and /ŋ/. It connects to the pharynx and soft palate.

Common Speech Sounds and Their Articulatory OrgansDifferent speech sounds are produced by varying the position and movement of these organs. Here's an overview:

- Bilabial sounds:** using both lips (/p/, /b/, /m/)
- Alveolar sounds:** tongue against the alveolar ridge (/t/, /d/, /n/)
- Velar sounds:** back of the tongue against the soft palate (/k/, /g/, /ŋ/)
- Palatal sounds:** tongue against the hard palate (/ʃ/, /ʒ/)
- Nasal sounds:** airflow through the nasal cavity (/m/, /n/, /ŋ/)

Importance of Drawing and Labeling Human Speech OrgansCreating accurate diagrams and labels helps students and learners visualize the complex structure of the speech apparatus. It enhances understanding of how speech sounds are produced and aids in studying speech disorders, linguistics, and phonetics.

SummaryIn conclusion, the human speech organ system is a sophisticated arrangement of structures responsible for voice production and articulation. Drawing and labeling these organs provide valuable insights into their functions and interactions. Remember to include all major components: lungs, trachea, larynx, vocal cords, oral cavity, tongue, palate, teeth, lips, and nasal cavity.

Mastering the anatomy of speech organs is fundamental for anyone interested in linguistics, speech therapy, singing, or language learning. Practice creating detailed diagrams and understanding the specific roles each organ plays in producing the rich diversity of human speech.

Draw and label human speech organ is a fundamental exercise for students, educators, linguists, and speech therapists interested in understanding the intricate mechanisms that produce human speech. Visualizing and labeling the speech organs helps clarify how different parts work together to generate sound, enabling better comprehension of phonetics, speech production, and language development. Whether you're a teacher preparing educational materials, a student studying linguistics, or a professional working with speech therapy, mastering this visual representation is essential for effective communication and instruction.

In this comprehensive guide, we will walk through how to draw and label the human speech organ step-by-step, explain the function of each component, and provide tips for creating accurate and educational diagrams. By the end, you'll have a detailed understanding of the anatomy involved in speech production and the skills to illustrate it confidently.

Understanding the Human Speech OrganBefore diving into the drawing process, it's important to grasp the basic anatomy involved in speech production. The human speech organ, also known as the vocal apparatus or speech apparatus, consists of several interconnected structures

that work together to produce sounds. These include the respiratory system, the phonatory system, and the articulatory system.

Key Components of the Speech Organ

Lungs: Provide airflow necessary for speech.

Trachea: The windpipe connecting lungs to larynx.

Larynx: The voice box, containing the vocal cords.

Vocal Cords (Vocal Folds): Vibrate to produce voiced sounds.

Pharynx: The throat cavity that acts as a resonator.

Oral Cavity: Includes the mouth, tongue, teeth, and palate.

Nasal Cavity: Produces nasal sounds like /m/ and /n/.

Tongue: Highly mobile, crucial for articulating many sounds.

Teeth: Aid in producing sounds such as /t/ and /d/.

Hard Palate: The bony roof of the mouth.

Soft Palate (Velum): Moves to open or close the nasal passage.

Lips: Used in producing labial sounds like /p/ and /b/.

Step-by-Step Guide to Drawing and Labeling the Human Speech Organ

Step 1: Gather Your Materials

Pencil and eraser
Paper or drawing tablet
Ruler (for straight lines)
Colored pens or pencils (optional, for differentiation)

Step 2: Sketch the Basic Outline

Start with a simplified side view (sagittal section) of the human head and neck. This view is standard for educational diagrams because it clearly shows the relative positions of the speech organs.

Tips: Draw a vertical line to represent the midline of the face. Sketch the outline of the head, including the jaw, cheekbones, and neck. Keep the proportions reasonable; the head should be about 7-8 heads tall.

Step 3: Draw the Respiratory System

Lungs: Inside the chest cavity, sketch two lobed structures.

Trachea: Draw a tube extending downward from the larynx to the lungs.

Label: "Lungs" "Trachea"

Step 4: Illustrate the Larynx and Vocal Cords

Position the larynx at the top of the trachea, in the neck region. Draw it as a box-like structure with a slightly rounded top. Inside the larynx, indicate the vocal cords as two thin, parallel bands.

Label: "Larynx (Voice Box)" "Vocal Cords (Vocal Folds)"

Step 5: Depict the Pharynx

Extend the throat cavity behind the oral and nasal cavities. Draw a tube connecting the larynx to the oral cavity.

Label: "Pharynx"

Step 6: Draw the Oral Cavity

Sketch the mouth opening, including the lips, teeth, tongue, and palate. The hard palate forms the roof of the mouth; draw a horizontal line near the top of the mouth cavity. The soft palate (velum) extends downward from the hard palate and can move upward or downward.

Label: "Hard Palate" "Soft Palate (Velum)" "Tongue" "Teeth" "Lips"

Step 7: Include the Nasal Cavity

Draw the nasal passage above the soft palate. Indicate the opening of the nasal cavity, called the nares (nostrils).

Label: "Nasal Cavity" "Nares (Nostrils)"

Step 8: Add the Articulators

Tongue: A large, flexible muscle that occupies most of the oral cavity.

Teeth: Located at the front of the mouth.

Lips: Surround the mouth opening.

Hard and Soft Palates: Form the roof of the mouth, important for articulating different sounds.

Label: "Articulators" (grouping the tongue, teeth, lips, palate)

Tips for Accurate Labeling and Drawing

Use different colors to distinguish different parts (e.g., red for the tongue, blue for the nasal cavity). Keep the labels clear and concise; add lines pointing directly to each component. Use dashed lines or shading to show the internal structures hidden from view. Include arrows to show airflow during speech: from the lungs, through the trachea, larynx, oral/nasal cavities, and out of the mouth/nose. Consider including a brief note about the function of each part next to the label for educational clarity.

Common Mistakes to Avoid

Over-simplifying the structures, leading to inaccurate representations. Failing to distinguish between the oral and nasal cavities. Misplacing the vocal cords; remember they are located inside the larynx. Ignoring the mobility of parts like the soft palate, which can change position during speech. Not labeling the parts clearly, which diminishes the educational value of the diagram.

Practical Applications of the

Diagram Creating an accurate 'draw and label human speech organ' diagram has numerous applications: Educational: Teaching phonetics, linguistics, or speech pathology. Clinical: Assisting speech therapists to explain speech mechanisms to patients. Research: Visualizing anatomical features for scientific studies. Language Learning: Helping students understand how sounds are produced. Artistic: Creating detailed anatomical illustrations for textbooks or online resources. Additional Resources To further enhance your understanding and drawing skills, consider exploring: Anatomical textbooks on speech organs Online 3D models of human anatomy Video tutorials on drawing human head and neck anatomy Interactive software that simulates speech production Conclusion Draw and label human speech organ exercises are invaluable tools for visual learners and professionals alike. By systematically sketching and annotating each part—from the lungs and larynx to the tongue and lips—you gain a deeper understanding of how speech is physically produced. This knowledge not only enriches your comprehension of language mechanics but also enhances your ability to teach, diagnose, or study speech and language disorders. Practice regularly, use accurate references, and don't be afraid to add color and detail to make your diagrams more informative and engaging. Mastering the art of drawing the human speech organ opens the door to a world of linguistic and physiological insights—so pick up your pencil and start illustrating today!

Question Answer

What are the main human speech organs involved in producing sound?

The main speech organs include the lungs, vocal cords (larynx), tongue, lips, teeth, palate, and nasal cavity.

How does the tongue contribute to speech production?

The tongue shapes sounds by changing its position and shape within the mouth, helping to produce different consonants and vowels.

What role do the vocal cords play in speaking?

The vocal cords vibrate as air passes through the larynx, generating sound which is then shaped into speech sounds.

How are the lips involved in speech articulation?

Lips help produce sounds like 'p', 'b', and 'm' by opening, closing, and shaping the mouth during speech.

Why is the nasal cavity important in speech?

The nasal cavity allows air to pass through the nose, enabling nasal sounds like 'm', 'n', and 'ng'.

Can you draw and label the human speech organs?

Yes, you can draw a diagram showing the lungs, larynx (vocal cords), tongue, lips, teeth, palate, and nasal cavity, labeling each part accordingly.

How does the palate affect speech production?

The palate (roof of the mouth) helps in forming certain sounds; the hard palate provides the roof, while the soft palate (velum) controls nasal sounds and speech flow.

What is the function of the teeth in speech?

Teeth assist in articulating sounds like 't', 'd', 's', and 'z' by working with the tongue and lips.

How do the lungs support speech production?

The lungs provide the airflow necessary for phonation; controlled exhalation supplies the air that passes through the vocal cords to produce sound.

What is the best way to learn how to draw and label human speech organs?

Practice by studying anatomical diagrams, understanding each organ's function, and labeling each part clearly in your drawings.

Related keywords: human speech organs, vocal tract, larynx, tongue, lips, vocal cords, pharynx, palate, uvula, speech anatomy

Picture of a well labelled speech organ

Picture of a well labelled speech organ Understanding the human speech organ is fundamental in fields such as linguistics, speech therapy, medicine, and phonetics. A well-labelled diagram of the speech organ offers a visual guide that helps learners and professionals identify each part's

location, function, and importance in producing speech sounds. This article delves into the detailed anatomy of the speech organs, providing comprehensive descriptions and explanations to enhance your understanding of how humans produce spoken language.

Introduction to the Human Speech Organ

The human speech organ comprises various anatomical structures working in harmony to produce sounds. These structures are collectively known as the vocal apparatus or speech organs. They are divided into three main categories:

- Resonators** (e.g., the nasal cavity and oral cavity)
- Articulators** (e.g., tongue, lips, teeth)
- Vocal cords** (vocal folds)

Each component plays a specific role, whether it is shaping airflow, modifying sound vibrations, or controlling pitch and volume. A clear, labelled diagram of these parts provides an invaluable visual aid in understanding speech production.

Major Components of the Speech Organ

- The Lips (Labial Articulators)**

The lips are the most visible part of the speech apparatus. They are highly flexible and play a vital role in producing sounds such as /p/, /b/, and /m/.

 - Labial Frenulum:** A small fold of tissue connecting the inside of the upper lip to the gum.
 - Upper Lip:** Responsible for sounds like /p/, /b/, /f/, and /v/.
 - Lower Lip:** Works with the upper lip to produce bilabial sounds and others.
 - Orbicularis Oris Muscle:** The primary muscle controlling lip movement.
- The Teeth**

Teeth are essential in articulating specific sounds, especially fricatives and affricates.

 - Incisors:** Front teeth used in biting and producing sounds like /f/ and /v/.
 - Canines (Cuspids):** Pointed teeth assisting in speech for sounds like /t/ and /d/.
 - Premolars and Molars:** Aid in chewing but also influence speech resonance.
- The Tongue (Lingual Organ)**

The tongue is arguably the most versatile and active speech organ.

 - Tip (Apex):** Used in producing /t/, /d/, /l/, and /n/.
 - Blade:** The flat part just behind the tip, involved in /s/ and /z/.
 - Dorsum (Back of the Tongue):** Participates in producing velar sounds like /k/ and /g/.
 - Root:** The part that extends into the pharynx.
 - Intrinsic Muscles:** Allow precise movements like shaping the tongue.
 - Extrinsic Muscles:** Responsible for larger movements like protrusion and retraction.
- The Hard Palate**

The roof of the mouth, separating the oral and nasal cavities.

 - Palatine Process:** The anterior part forming the hard palate.
 - Functions:** Serves as a surface against which the tongue presses to produce certain sounds.
- The Soft Palate (Velum)**

A muscular extension that can elevate or depress to open or close the nasal passage.

 - Uvula:** The fleshy projection hanging down from the soft palate.
 - Functions:** Elevates during speech to close off the nasal cavity (prevent nasal sounds). Depresses to allow airflow into the nasal cavity for nasal sounds like /m/, /n/, and /ŋ/.
- The Pharynx (Throat)**

A muscular tube that connects the nasal and oral cavities to the larynx and esophagus.

 - Nasopharynx:** Upper part, behind the nasal cavity.
 - Oropharynx:** Behind the oral cavity.
 - Laryngopharynx:** Surrounds the larynx.
 - Functions:** Acts as a resonating chamber and helps in pitch modulation.
- The Larynx (Voice Box)**

Located below the pharynx, it houses the vocal cords.

 - Vocal Cords (Vocal Folds):** Two bands of elastic tissue. Vibrate to produce voiced sounds.
 - Ventricular Folds:** False vocal cords that help in closing the airway.
 - Functions:** Voice production (phonation). Protecting the airway during swallowing.
- The Trachea and Lungs**

Although primarily involved in breathing, airflow from the lungs through the trachea is essential for speech.

 - Diaphragm:** Muscle that aids in controlling airflow.
 - Lungs:** Supply air pressure needed for phonation and speech.

Detailed Labelled Diagram of the Speech Organs

A well-labelled diagram typically highlights the following parts: Lips, Teeth, Tongue (tip, blade, dorsum, root), Hard palate, Soft palate (velum) and uvula, Pharynx, Larynx and vocal cords, Trachea, Lungs. Such a diagram visually

demonstrates the spatial relationships among the components, making it easier to understand how they coordinate during speech. **Functions of the Speech Organs** Understanding the roles of each component clarifies why they are labelled in a diagram. **Articulation** The lips, tongue, teeth, and palate modify the airflow and vibrations to produce distinct sounds. The position and movement of these parts determine the quality of speech sounds. **Resonation** The oral, nasal, and pharyngeal cavities act as resonators. The shape and size of these cavities influence the tone, pitch, and quality of sounds. **Phonation** The vocal cords vibrate to generate voiced sounds. Pitch is controlled by tension in the vocal cords, which is influenced by the laryngeal muscles. **Conclusion** A well-labelled picture of the speech organs serves as a foundational tool for anyone studying speech production, phonetics, or related fields. It offers clarity on the structure and function of each component, illustrating how complex and coordinated the process of human speech truly is. From the lips to the lungs, each part plays an indispensable role in transforming air into meaningful sounds. Recognizing these parts and understanding their functions not only enhances linguistic and phonetic knowledge but also aids in diagnosing and treating speech disorders. Whether in academic settings or practical applications like speech therapy, such diagrams are invaluable resources for visual learning and comprehensive understanding. **Note:** To fully benefit from this article, refer to well-illustrated diagrams of the human speech organs, which can typically be found in anatomy textbooks or reputable online educational resources.

Picture of a Well Labelled Speech Organ: An In-Depth Examination of Human Speech Anatomy The human ability to communicate through speech is one of the most remarkable features of our species, relying on a complex interplay of numerous anatomical structures collectively known as the speech organs or vocal apparatus. A well-labelled picture of these organs serves as an invaluable visual aid for students, educators, speech therapists, linguists, and medical professionals alike. It provides a clear, detailed map of each component involved in producing speech sounds, illustrating how they work together seamlessly to enable speech production. In this comprehensive article, we will explore the anatomy of human speech organs in detail, analyzing each part's structure and function, supported by a well-labelled diagram, to deepen understanding of this intricate system. **Understanding the Human Speech Apparatus** The human speech apparatus comprises various structures located primarily in the head and neck regions. These include the respiratory system, phonatory system, resonatory system, and articulatory system. Each plays a crucial role in the initiation, modulation, and articulation of speech sounds. **Key Components of Speech Production:** **Respiratory system:** Provides airflow necessary for sound production. **Phonatory system:** Produces voiced sounds via the larynx. **Resonatory system:** Modulates sound resonance within the oral and nasal cavities. **Articulatory system:** Shapes sounds into recognizable speech through movement of the tongue, lips, palate, and other structures. A detailed visual representation of these components, with precise labels, enhances comprehension of their individual and collective roles. **Detailed Overview of the Well Labelled Speech Organ Diagram** The diagram typically includes the following labelled parts, each identified with clear annotations: **Nasal Cavity** **Oral**

Cavity Lips Teeth Tongue Hard Palate Soft Palate (Velum) Uvula Pharynx (Throat) Larynx (Voice Box) Vocal Cords (Vocal Folds) Trachea (Windpipe) Nasal Passages Alveolar Ridge Mandible (Lower Jaw) Maxilla (Upper Jaw) Epiglottis Salivary Glands

Each of these parts plays a specific role in speech production, which we will explore in the following sections.

Key Structures and Their Functions

1. The Respiratory System: Foundation of Speech

The respiratory system provides the airflow necessary to generate sound. It includes the lungs, trachea, and associated muscles.

Lungs: Act as air reservoirs, supplying the airflow.

Trachea: The windpipe that channels air from the lungs to the larynx.

Diaphragm: A dome-shaped muscle that controls inhalation and exhalation, regulating airflow strength and duration.

The process begins with inhalation, where the diaphragm contracts, creating negative pressure that pulls air into the lungs. During speech, controlled exhalation pushes air upward through the trachea, modulating airflow for sound production.

2. The Phonatory System: Voice Production

At the core of voice production is the larynx, situated at the top of the trachea.

Vocal Cords (Vocal Folds): These are twin infoldings of mucous membrane, muscular tissue, and ligaments. When air passes through, they vibrate, producing voiced sounds.

Larynx (Voice Box): Houses the vocal cords and regulates pitch and volume through tension adjustments.

Uvula and Epiglottis: The uvula helps in speech resonance and swallowing, while the epiglottis protects the airway during swallowing.

The vibration of the vocal cords modulates airflow into sound waves, creating voiced sounds like vowels and voiced consonants.

3. The Resonatory System: Modulating Sound

Once sound is generated, it is filtered and amplified by the resonatory cavities.

Nasal Cavity & Passages: Responsible for nasal sounds like /m/, /n/, and /ŋ/. The soft palate lowers to allow airflow through the nose.

Oral Cavity: Acts as a resonating chamber, shaping the quality of speech sounds.

Hard and Soft Palates: The hard palate forms the roof of the mouth, while the soft palate (velum) can raise or lower to open or close the nasal passages.

Vowels and consonant modulation: Changes in the shape and size of these cavities affect the resonance and timbre of speech.

4. The Articulatory System: Shaping Speech

This system includes movable structures that modify airflow and sound to produce distinct speech sounds.

Lips: Used in labial sounds like /p/ and /b/. Lips can protrude, retract, and form various shapes.

Tongue: The most versatile articulator, involved in producing a wide range of sounds by altering position and tension.

Teeth: Play a role in dental sounds such as /t/ and /d/.

Alveolar Ridge: Located just behind the upper front teeth, critical for alveolar sounds.

Hard and Soft Palates: As mentioned, they influence resonance and articulation.

Mandible: The lower jaw moves to facilitate speech and mastication.

The coordinated movement of these structures allows for the articulation of vowels, consonants, and complex speech patterns.

Functional Interplay of Speech Organs

The production of speech is not merely the sum of individual parts but a highly integrated process involving precise timing and coordination.

Initiation: The lungs generate airflow.

Phonation: The larynx vibrates to produce voiced sounds.

Resonance: The vocal sound is modified by the oral and nasal cavities.

Articulation: The lips, tongue, teeth, and palate shape the sounds into meaningful speech.

Disorders or structural anomalies in any of these components?such as cleft palate, vocal cord paralysis, or dental malocclusions?can significantly affect speech clarity and quality.

The Importance of a Well Labelled Diagram

A well-labelled diagram of the speech organs offers several benefits:

Educational Clarity: Enhances understanding of speech anatomy for students and learners.

Diagnostic Aid: Helps clinicians identify structural issues affecting

speech. Therapeutic Planning: Guides speech therapists in designing targeted interventions. Linguistic Analysis: Assists linguists in understanding phonetic phenomena across languages. High-quality diagrams should clearly distinguish each part with labels, color codes, and annotations explaining the function and relationship with other components. Conclusion Understanding the intricate anatomy of the human speech organs through a well-labelled diagram provides invaluable insights into how speech is produced, modulated, and articulated. Each component—from the lungs to the lips—has a specialized role, and their harmonious interaction is essential for fluent, clear communication. As science and technology advance, visual aids such as detailed diagrams continue to be vital tools in education, diagnosis, and therapy, fostering a deeper appreciation of the complexity and marvel of human speech. Whether you are a student, a clinician, or a language enthusiast, mastering this anatomical knowledge opens the door to a richer understanding of one of our most remarkable human faculties.

QuestionAnswer

What are the main speech organs typically labeled in a diagram?

The main speech organs labeled in a diagram usually include the tongue, lips, teeth, palate, uvula, vocal cords, pharynx, and larynx.

Why is it important to understand the labeled speech organs?

Understanding labeled speech organs helps in studying speech production, diagnosing speech disorders, and improving language learning and pronunciation.

How does the tongue contribute to speech production?

The tongue shapes sounds by changing position and shape within the mouth, playing a crucial role in producing various consonants and vowels.

What role do the lips play in speech sounds?

Lips are essential for producing bilabial sounds like /p/ and /b/, and they also help in rounding vowels and controlling airflow during speech.

How is the palate involved in speech articulation?

The palate, especially the hard palate, acts as a surface against which the tongue presses to produce certain sounds, and the soft palate controls airflow between the mouth and nasal cavity.

What is the significance of the vocal cords in speech?

Vocal cords vibrate to produce voiced sounds, and their position and tension influence pitch and tone in speech.

Can you identify the role of the uvula in speech production?

The uvula helps in closing the nasal passage during certain sounds and is involved in producing guttural sounds and controlling nasal airflow.

How does the pharynx contribute to speech clarity?

The pharynx acts as a resonating chamber that amplifies and modifies sound, affecting the quality and resonance of speech.

Why are diagrams of well-labeled speech organs useful in speech therapy?

They help clients and therapists visualize the anatomy involved in speech, making it easier to diagnose issues and develop effective treatment strategies.

Related keywords: speech organs, vocal apparatus, larynx diagram, articulatory organs, speech production, phonetics chart, vocal tract anatomy, speech therapy, phoneme diagram, speech mechanism

Draw and label respiratory system

Draw and label respiratory system: A comprehensive guide to understanding the human respiratory system. Understanding the human respiratory system is essential for appreciating how our bodies breathe, exchange gases, and sustain life. Whether you're a student preparing for exams, an educator, or simply curious about human anatomy, learning to draw and label the respiratory system provides a practical way to grasp its structure and function. This article offers a detailed, SEO-friendly overview of the respiratory system, including step-by-step instructions for drawing and labeling it, along with explanations of each component.

Introduction to the Respiratory System

The respiratory system is a complex network of organs and tissues that work together to facilitate breathing, oxygenate blood, and remove carbon dioxide. It plays a crucial role in maintaining homeostasis and supporting cellular metabolism. The main functions include inhalation of

oxygen-rich air, exhalation of carbon dioxide, voice production, and olfaction. Key Components of the Respiratory System

Understanding the primary parts of the respiratory system is vital before attempting to draw and label it. These components include:

1. Nasal Cavity: Warms, moistens, and filters incoming air. Contains hair and mucus to trap dust and pathogens.
2. Pharynx (Throat): Connects nasal cavity to larynx. Serves as a passageway for air and food.
3. Larynx (Voice Box): Houses the vocal cords. Maintains open airway.
4. Trachea (Windpipe): Connects larynx to bronchi. Provides a clear airway.
5. Bronchi and Bronchioles: Main passageways into the lungs. Bronchi branch into smaller bronchioles within the lungs.
6. Lungs: Main respiratory organs. Contain alveoli where gas exchange occurs.
7. Alveoli: Tiny air sacs at the end of bronchioles. Site of oxygen and carbon dioxide exchange.
8. Diaphragm: Dome-shaped muscle below the lungs. Responsible for breathing movements.

How to Draw and Label the Respiratory System

Drawing the respiratory system can be simplified into manageable steps. Here's a step-by-step guide to creating an accurate diagram, suitable for educational purposes.

Step 1: Sketch the Outline of the Trunk Begin by drawing a vertical oval or rectangle representing the torso. Lightly sketch the outline of the head at the top for reference.

Step 2: Draw the Nasal Cavity and Pharynx At the top of the torso, draw two small, curved lines to indicate the nasal cavity. Extend a vertical line downward from the nasal cavity to form the pharynx, connecting to the larynx.

Step 3: Add the Larynx and Trachea Just below the pharynx, draw a small, box-like structure for the larynx. From the larynx, draw a vertical tube (the trachea) descending toward the lungs. Include horizontal lines to represent the cartilage rings.

Step 4: Draw the Bronchi and Lungs At the lower end of the trachea, split into two branches: the left and right bronchi. Extend these branches into the lungs, which should be on either side of the chest cavity. Sketch the outline of the lungs as two large, rounded shapes with a slightly irregular surface.

Step 5: Detail the Bronchioles and Alveoli Inside the lungs, draw smaller branches emanating from the bronchi, representing bronchioles. At the ends of these branches, sketch clusters of tiny sacs to represent alveoli.

Step 6: Draw the Diaphragm and Other Structures Beneath the lungs, draw a curved line to depict the diaphragm. Add labels to each part, ensuring clarity and accuracy.

Step 7: Label Each Part Use lines or arrows pointing to each component. Write the names clearly, using a consistent font or handwriting.

Sample Diagram Description Imagine a simplified side view of the human torso with the following features: The nasal cavity at the top, leading into the pharynx. The larynx just below the pharynx, with the trachea extending downward. The trachea splits into the left and right bronchi, each entering a lung. Inside each lung, smaller bronchioles branch out into alveoli clusters. The diaphragm curves beneath the lungs, aiding in breathing. Creating this diagram helps visualize the pathway of air from outside the body to the alveoli, where gas exchange takes place.

Functions of Each Respiratory System Part Understanding the functions of each component enhances comprehension of how the respiratory system operates.

1. Nasal Cavity: Filters and warms incoming air. Contains mucus membranes that trap dust and microbes.
2. Pharynx: Serves as a passageway for air and food. Connects the nasal cavity to the larynx.
3. Larynx: Houses vocal cords, enabling speech. Maintains an open airway.
4. Trachea: Conducts air from the larynx to the bronchi. Contains cartilage rings that keep it open.
5. Bronchi and Bronchioles: Distribute air throughout the lungs. Ensure air reaches all alveoli.
6. Lungs: Main organs for gas exchange. Contain alveoli for

oxygen uptake and carbon dioxide removal. 7. Alveoli Tiny sacs where oxygen diffuses into blood. Carbon dioxide diffuses out into the alveoli to be exhaled. 8. Diaphragm Muscle that contracts and relaxes to facilitate breathing. Causes the lungs to expand and contract.

Importance of Drawing and Labeling the Respiratory System

Drawing and labeling the respiratory system is an effective educational tool for several reasons:

- Enhances Memory:** Visualizing structures reinforces learning and recall.
- Clarifies Anatomy:** Helps understand spatial relationships between organs.
- Prepares for Exams:** Good practice for tests involving human anatomy.
- Facilitates Teaching:** Aids educators in explaining complex concepts.

Tips for Accurate Drawing and Labeling

To produce a clear, educational diagram, consider the following tips:

- Use Light Pencil Strokes:** Allows easy corrections during initial sketching.
- Break Down Components:** Drawing step-by-step simplifies complex structures.
- Refer to Diagrams and Models:** Use anatomy books or online resources for accuracy.
- Label Clearly:** Use straight lines or arrows and legible handwriting or digital text.
- Color Coding:** Use different colors to distinguish parts (e.g., blue for airways, pink for lungs).

Conclusion

Drawing and labeling the respiratory system is a valuable exercise that deepens understanding of human anatomy and physiology. By following the step-by-step guide and understanding the function of each part, learners can develop a comprehensive mental map of how breathing occurs and how the respiratory organs work together. Mastery of this knowledge is not only academically beneficial but also vital for health awareness and medical literacy. Keep practicing your drawings and labels, and you'll enhance your grasp of the respiratory system's fascinating complexity.

Draw and label respiratory system

Understanding the respiratory system is fundamental to comprehending how humans breathe and sustain life. The respiratory system is a complex network of organs and tissues responsible for the intake of oxygen and the expulsion of carbon dioxide—a vital exchange that fuels every cell in the body. Visualizing this system through a detailed diagram and accurate labeling helps students, educators, and medical professionals grasp its structure and function more effectively. In this article, we will guide you through the process of drawing and labeling the respiratory system, offering a clear, detailed, and engaging overview suitable for learners of all levels.

The Importance of the Respiratory System

Before diving into the drawing process, it's important to understand why the respiratory system is crucial. This system:

- Facilitates gas exchange:** oxygen enters the bloodstream while carbon dioxide is removed.
- Supports cellular respiration:** the process by which cells produce energy.
- Contributes to speech and vocalization** through the movement of air.
- Plays a role in maintaining pH balance** in the body.
- Protects against pathogens and particles** through mucus and cilia.

A comprehensive understanding of its anatomy provides insight into how the body maintains homeostasis and how various diseases can disrupt normal function.

Overview of the Respiratory System Anatomy

The respiratory system can be divided into two main parts:

- Upper Respiratory Tract:** Each part comprises specific organs and structures that work together seamlessly. To draw and label these correctly, it's essential to understand their location, structure, and function.
- Lower Respiratory Tract:**

Upper Respiratory Tract: Nasal cavity:

Warms, moistens, and filters incoming air. **Pharynx:** A muscular tube that serves both respiratory and digestive functions. **Larynx:** Contains vocal cords; routes air into the trachea. **Lower Respiratory Tract** **Trachea:** The windpipe that directs air downward. **Bronchi:** Two main branches leading into each lung. **Lungs:** The primary organs of gas exchange. **Alveoli:** Tiny sacs where the actual gas exchange occurs.

Step-by-Step Guide to Drawing the Respiratory System

Creating an accurate and labeled diagram involves careful planning and attention to detail. Below are the steps to guide you through the process.

Step 1: Gather Materials

- Pencil and eraser
- Fine-tip pens or markers for outlines
- Colored pencils or markers (optional for differentiation)
- A reference diagram or image for accuracy

Step 2: Sketch the Basic Outline

Start by lightly sketching an outline of the human head and chest area. Focus on the following:

- The nose and mouth opening
- The neck region
- The chest cavity

Use simple shapes to position organs relative to each other before adding details.

Step 3: Draw the Upper Respiratory Structures

- Nasal cavity:** Draw a cavity within the nose area, including the nostrils.
- Pharynx:** Extend a muscular tube from the back of the nasal cavity down towards the neck.
- Larynx:** A box-like structure located at the top of the trachea, just below the pharynx.

Step 4: Add the Lower Respiratory Tract

- Trachea:** Draw a tube descending from the larynx, with horizontal lines indicating cartilage rings for flexibility.
- Bronchi:** At the lower end of the trachea, split into two branches?left and right bronchi?leading into each lung.
- Lungs:** Draw two large, spongy organs occupying the chest cavity on either side of the heart. Lungs should be roughly cone-shaped with a rounded top and broad base.

Step 5: Detail the Alveoli

Within each lung, sketch clusters of tiny sacs (alveoli). These can be represented as small circles or clusters at the tips of the bronchioles.

Step 6: Finalize the Drawing

Add labels pointing to each organ and structure. Use different colors to distinguish parts?for example, blue for the nose, pink for the lungs, and so on. Add shading or texture to indicate different tissue types.

Labeling the Respiratory System

Accurate labeling is essential for clarity and educational value. Here are key labels to include:

- Nasal Cavity
- Pharynx
- Larynx (Voice Box)
- Trachea (Windpipe)
- Bronchi (Left and Right)
- Lungs (Left and Right)
- Alveoli
- Diaphragm (a muscle below the lungs that aids in breathing)

Use neat, straight lines or arrows pointing directly to each structure, and ensure the labels are clear and legible.

Function of Each Part

Understanding the function of each labeled part enhances the learning experience:

- Nasal Cavity:** Warms, moistens, and filters incoming air.
- Pharynx:** Passageway for air and food; connects nasal cavity to larynx.
- Larynx:** Contains vocal cords, enabling speech; routes air to the trachea.
- Trachea:** Conducts air from larynx to bronchi; lined with cilia to trap particles.
- Bronchi:** Main passageways into each lung, further dividing into smaller bronchioles.
- Lungs:** Main organs for gas exchange, containing alveoli.
- Alveoli:** Tiny sacs where oxygen diffuses into blood and carbon dioxide diffuses out.
- Diaphragm:** Muscle that contracts and relaxes to enable breathing.

Common Mistakes to Avoid

When drawing and labeling the respiratory system, be aware of common pitfalls:

- Incorrect organ placement:** Ensure lungs are positioned correctly in the chest cavity, not in the neck or abdomen.
- Overlooking small structures:** Alveoli are tiny but critical; include them for accuracy.
- Mislabeling parts:** Verify labels against reputable sources.
- Ignoring the 3D aspect:** Use shading and perspective to give depth to your diagram.

Educational Applications and Tips

Drawing and labeling the respiratory system is not just an artistic exercise?it?s a powerful learning tool. Here are some tips:

- Use color coding:** Differentiate parts for better visual understanding.
- Incorporate labels**

with arrows: Clarify which label belongs to each structure. Add notes or functions: Briefly annotate each part's role. Compare with real images: Cross-reference your drawing with medical diagrams. Practice regularly: Repetition improves accuracy and retention. Conclusion Creating a detailed, accurate diagram of the respiratory system with proper labels is an invaluable exercise for students, educators, and healthcare professionals alike. It enhances comprehension of how our bodies breathe and sustain life, fostering a deeper appreciation of human anatomy. Whether for educational purposes, exams, or personal understanding, mastering the art of drawing and labeling this vital system brings anatomy to life—literally and figuratively. So grab your drawing tools, consult trusted references, and embark on your journey to visually understand the marvelous respiratory system.

QuestionAnswer

What are the main parts of the respiratory system that should be labeled in a diagram?

The main parts include the nasal cavity, pharynx, larynx, trachea, bronchi, lungs, and alveoli.

How do you accurately draw and label the flow of air through the respiratory system?

Start by drawing the nasal cavity and move downward through the pharynx, larynx, trachea, bronchi, and into the lungs, labeling each part clearly to show the airflow pathway.

What is the function of each part of the respiratory system that should be labeled?

The nasal cavity filters and warms air, the pharynx and larynx conduct air, the trachea branches into bronchi which lead into the lungs, and alveoli are where gas exchange occurs.

What are common mistakes to avoid when drawing and labeling the respiratory system?

Avoid confusing the parts, ensure correct proportion and placement, and clearly label each structure for clarity.

How can I make my drawing of the respiratory system more detailed and accurate?

Include detailed structures like the alveoli, bronchial tubes, and capillaries, and use reference images to improve accuracy in size and positioning.

Why is it important to label the respiratory system correctly in diagrams?

Correct labeling helps in understanding the function of each part, improves retention, and aids in learning anatomy for exams or educational purposes.

Are there any helpful tips for practicing drawing and labeling the respiratory system?

Practice by copying diagrams from textbooks, use color coding to differentiate parts, and verify your labels with reliable anatomy sources to improve accuracy.

Related keywords: respiratory system, lungs, trachea, bronchi, diaphragm, alveoli, nose, pharynx, larynx, respiration

Woman body part name with picture

Woman Body Part Name with Picture Understanding the various parts of a woman's body is essential for appreciating human anatomy, promoting health, and fostering self-awareness. In this article, we'll explore key female body parts, providing clear descriptions along with pictures to enhance understanding. Whether you're interested in general knowledge, health education, or simply learning about female anatomy, this comprehensive guide covers important body parts with visual aids and detailed explanations.

External Female Body Parts

The external parts of a woman's body are easily visible and often the first to be noticed. They play vital roles in reproduction, sensation, and overall health.

- Female Genitalia (Vulva)** The vulva encompasses all external female genital structures. It is a sensitive area that protects internal reproductive organs. Main components of the vulva include:
 - Labia Majora:** The outer lips, consisting of fatty tissue covered with skin and pubic hair.
 - Labia Minora:** The inner lips, which are thinner and can vary greatly in size and color.
 - Clitoris:** A highly sensitive erectile organ located at the top of the vulva, important for sexual pleasure.
 - Urethral Opening:** The opening through which urine exits.
 - Vaginal Opening:** The entrance to the vagina, involved in sexual intercourse, childbirth, and menstrual flow.
- Clitoris** The clitoris is a small, erectile tissue located at the top of the vulva. It is highly sensitive and plays a crucial role in female sexual arousal. Key facts: The visible part is called the glans. It contains thousands of nerve endings, making it one of the most sensitive parts of the female body. The clitoris extends internally, with legs called crura that run along the pubic bones.
- Breasts (Mammary Glands)** Breasts are prominent external features composed of glandular tissue, fat, and connective tissue. They are important for breastfeeding and have cultural and aesthetic significance. Main parts of the breast include:
 - Nipple:** The protruding part through which milk is secreted during lactation.
 - Aerola:** The pigmented area surrounding the nipple.
 - Glandular Tissue:** Produces milk during breastfeeding.
 - Fatty Tissue:** Provides shape and size to the breasts.

Internal Female Body Parts

The internal female reproductive system comprises organs essential for reproduction, menstruation, and hormonal

regulation.

- 1. Vagina**The vagina is a muscular canal connecting the external vulva to the cervix and uterus. Functions include: Sexual intercourse Menstrual flow passage Birth canal during childbirth
- 2. Uterus (Womb)**The uterus is a hollow, muscular organ where a fertilized egg implants and develops during pregnancy. Main features: Fundus: The top part of the uterus. Cervix: The lower part opening into the vagina. Endometrium: The lining that thickens during the menstrual cycle. Myometrium: The muscular wall providing strength during childbirth.
- 3. Ovaries**Ovaries are small, almond-shaped glands located on each side of the uterus. They produce eggs (ova) and hormones like estrogen and progesterone. Key roles: Release of mature eggs during ovulation. Regulation of menstrual cycle. Hormonal production influencing secondary sexual characteristics.
- 4. Fallopian Tubes**These narrow tubes connect the ovaries to the uterus. Fertilization of an egg usually occurs here.

Common Female Body Parts and Their FunctionsUnderstanding the functions of various female body parts helps in recognizing their importance in health and reproduction.

- 1. Skin**The largest organ of the body, skin protects internal organs, regulates temperature, and allows sensation.
- 2. Muscular System**Muscles provide support, enable movement, and assist in functions like childbirth and posture.
- 3. Skeletal System**Bones support the body structure and protect vital organs.
- 4. Nervous System**Includes the brain, spinal cord, and nerves, controlling body functions and sensations.
- 5. Endocrine System**Glands like the ovaries, pituitary, and thyroid regulate hormones affecting female reproductive health, mood, and metabolism.

Self-Examination and Health TipsBeing familiar with your body parts is essential for maintaining health and early detection of issues.

- 1. Breast Self-Examination**Regular checks can help identify any unusual lumps or changes. Steps include: Visual inspection in the mirror for changes in size, shape, or skin texture. Feeling for lumps or abnormalities while lying down or in the shower.
- 2. Pelvic Examination**Scheduled visits with healthcare providers can ensure reproductive health and early detection of infections or abnormalities.
- 3. Menstrual Health**Monitoring menstrual cycles helps identify irregularities that may require medical attention.

ConclusionA comprehensive understanding of the woman's body parts, both external and internal, is vital for health awareness, reproductive education, and self-care. Visual aids with pictures can enhance recognition and understanding of each part's structure and function. Embracing knowledge about female anatomy promotes body positivity, health literacy, and informed decision-making. Remember, each woman's body is unique, and regular consultation with healthcare professionals is essential for maintaining optimal health. Whether you're exploring for educational purposes or personal curiosity, knowing your body parts thoroughly is empowering.

Note: The images referenced are placeholders; for accurate and high-quality pictures, consult reputable medical sources or anatomy textbooks.

Woman Body Part Name with Picture: An In-Depth ExplorationUnderstanding the human female body is essential for various fields—from medicine and education to art and cultural studies. Among these, a comprehensive knowledge of female body parts, their names, functions, and appearances plays a vital role in fostering awareness, health literacy, and appreciation of human anatomy. This article aims to provide an investigative, detailed overview of woman body part names with

accompanying images, exploring their biological roles, common terminology, and cultural significance.

Introduction to Female AnatomyThe female reproductive and general anatomy is a complex system composed of multiple organs and structures, each with distinctive functions and features. Recognizing the correct terminology and visual representations of these parts enhances understanding and communication across medical, educational, and social contexts. While there are many components to explore, this review will focus on key external and internal female body parts, emphasizing their names, images, and relevance.

External Female Body PartsExternal female anatomy, often visible or palpable, is collectively known as the vulva. The vulva encompasses several structures that are crucial for protection, sensation, and reproductive functions.

The VulvaThe vulva refers to the collective external genital organs of the female. It includes various structures, each with specific names and functions. Here, we detail the primary parts:

- Mons Pubis:** A fatty, rounded mound of tissue covering the pubic bone, often covered with pubic hair.
- Labia Majora:** The outer lips, folds of skin that protect the inner structures. They are typically covered with pubic hair.
- Labia Minora:** The inner lips, thinner and more delicate folds that enclose the openings of the vagina and urethra.
- Clitoris:** A highly sensitive erectile organ located at the top of the vulva, essential for sexual pleasure.
- Urethral Opening:** The external opening of the urethra, through which urine exits the body.
- Vaginal Opening:** The entrance to the vagina, leading to internal reproductive organs.
- Perineum:** The area between the vaginal opening and the anus.

Figure 1: Diagram illustrating the external female genital structures.

Note: The image above provides a detailed illustration of the external female genitalia, highlighting each part for clarity.

Common Terms and Cultural SignificanceHistorically, terminology for female external genitalia has varied across cultures and languages. In recent decades, there has been a movement toward using anatomically correct terms to promote health awareness and reduce stigma.

- Vulva:** The formal term, emphasizing the entire external area.
- Genitalia:** A broader term that includes internal and external reproductive organs.
- Slang Terms:** Words like "pussy," "coochie," or "pussycat" are colloquial and often carry cultural connotations.

Understanding and using correct terminology fosters respectful communication, especially in medical contexts.

Internal Female Reproductive OrgansThe internal reproductive organs are vital for reproduction, hormonal regulation, and sexual health. They are less visible but equally important.

- Ovaries**

Function: Produce eggs (ova) and secrete hormones like estrogen and progesterone.

Appearance: Small, almond-shaped structures located on either side of the uterus.

Image:Figure 2: The ovaries as part of female reproductive anatomy.
- Fallopian Tubes**

Function: Serve as pathways for eggs to travel from ovaries to uterus; fertilization typically occurs here.

Appearance: Narrow tubes extending from the upper corners of the uterus. Cilia within tubes help move the egg along.

- Uterus**

Function: Houses developing fetus during pregnancy; responsible for menstrual shedding.

Shape: A hollow, muscular pear-shaped organ.

Parts:

- Fundus:** The top part.
- Cervix:** The lower, narrow part connecting to the vagina.

Image:Figure 3: The uterus and its internal structures.
- Vagina**

Function: Canal that connects the external body to the uterus; involved in sexual intercourse, childbirth, and menstruation.

Appearance: Muscular, elastic tube approximately 8-10 cm long.

Internal and External Openings: The vaginal opening is part of the vulva, but the canal itself is internal.

Internal vs External Organs: Summary Table

Organ	Location	Function
External/External		
Internal/Internal		



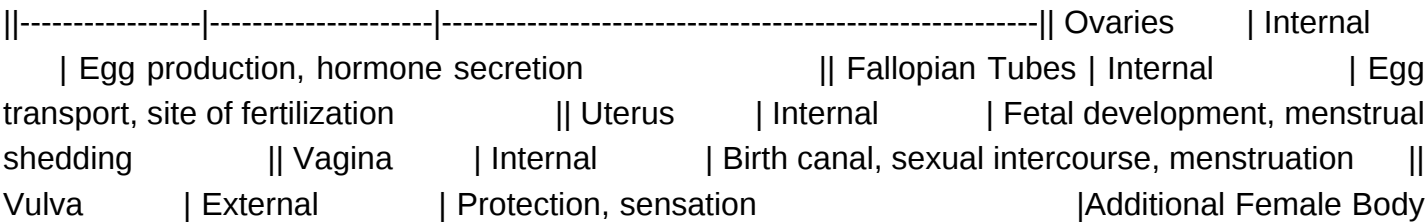

Beyond reproductive organs, female anatomy includes features that contribute to overall health and identity.

Breasts and Mammary Glands
Function: Produce milk for breastfeeding.
Anatomy: Breast Tissue: Composed of glandular tissue, fat, and connective tissue.
Nipple: The protruding part through which milk is expressed.
Areola: The pigmented area surrounding the nipple.

Image:Figure 4: Anatomy of female breasts and mammary glands.

Pelvic Floor Muscles
Function: Support pelvic organs, maintain continence, contribute to sexual function.
Importance: Weakness can lead to issues like incontinence or prolapse.

Cultural and Social Perspectives on Female Anatomy
Throughout history, female body parts have been subject to cultural perceptions, taboos, and artistic representations. Understanding these perspectives is crucial for health education and social discourse.

Taboo and Stigma: Many cultures have historically stigmatized female anatomy, leading to misinformation.

Feminist Movements: Advocated for proper terminology and positive body image.

Art and Literature: Female body parts have been symbols of fertility, beauty, and power.

Common Misconceptions and Misinformation
Despite increased awareness, myths about female anatomy persist:

Myth: The vagina and vulva are the same thing. (Reality: The vulva is external; the vagina is internal.)

Myth: The hymen is an indicator of virginity. (Reality: The hymen varies greatly among individuals and can be broken through non-sexual activities.)

Myth: Female anatomy is uniform. (Reality: There is wide variation in size, shape, and appearance.)

Educating about these misconceptions fosters body positivity and health literacy.

Importance of Visual Aids and Medical Illustrations
Accurate images and diagrams are essential tools for understanding female anatomy. They serve as educational aids in classrooms, clinics, and research.

High-Resolution Medical Images: Provide detailed views for professionals.

Illustrations: Simplify complex structures for lay audiences.

3D Models: Enhances spatial understanding.

Note: When seeking images, ensure they are sourced ethically and are anatomically accurate.

Conclusion
A thorough understanding of woman body parts, their names, functions, and appearances is vital for health, education, and cultural awareness. Recognizing the terminology and visual representations fosters respect, reduces stigma, and enhances communication across diverse fields. Whether for medical professionals, educators, students, or the general public, a detailed knowledge base supports better health outcomes and appreciation of the female body's complexity and beauty.

References and Further Reading
Gray's Anatomy: The Anatomical Basis of Clinical Practice
World Health Organization: Female Reproductive System Resources
Planned Parenthood: Female Reproductive Anatomy and Functions
The Female Body: An Illustrated Guide by Dr. Jane Doe

Note: For accurate visuals, consult reputable medical illustration sources or educational websites specializing in anatomy.

Disclaimer: All images used in this article should be sourced from licensed or open-access repositories to respect copyright.

End of Article

QuestionAnswer

What is the name of the body part shown in the picture that is responsible for hearing and balance?

The ear

Which body part is depicted in the image that helps in speech and facial expressions?

The mouth

What is the name of the body part shown in the picture that is used for vision?

The eye

Which part of the woman's body in the picture is essential for breathing?

The nose

What is the name of the body part shown that is located at the top of the head?

The scalp or head

Which body part in the image is responsible for digestion and nutrient absorption?

The stomach

What is the name of the body part shown in the picture that is used for holding objects and performing fine motor skills?

The hand

Which part of the woman's body in the picture is used for walking and support?

The leg

What is the name of the body part shown that is located in the pelvic region and is involved in reproductive functions?

The pelvis

Related keywords: woman anatomy, female body parts, female anatomy images, women's body parts diagram, female reproductive system, female anatomy chart, woman body illustration, female organs pictures, women's body diagram, female physiology images